Patiente 43ans

- Motif : Arrêt matières depuis 2j, des gaz depuis 24h, douleurs abdominales insomniantes.
- ATCD:
  - Exogénose
  - Appendicectomie et salpingectomie

ASSIS

D
DEBOUT
2048

DEBOUT
D

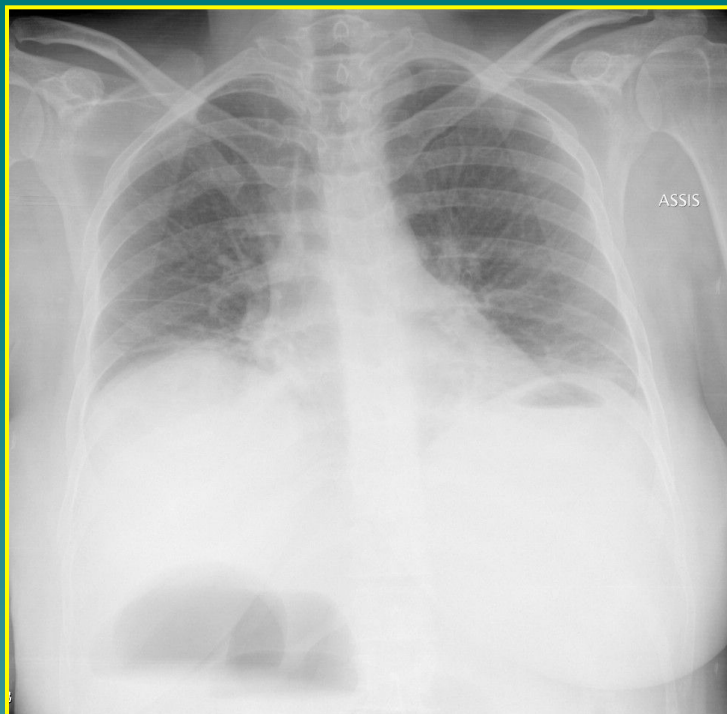

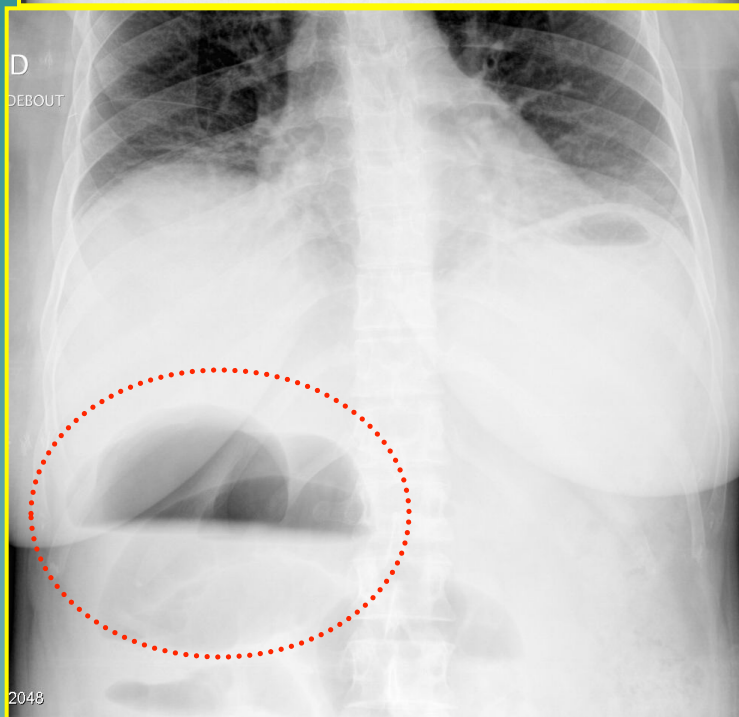

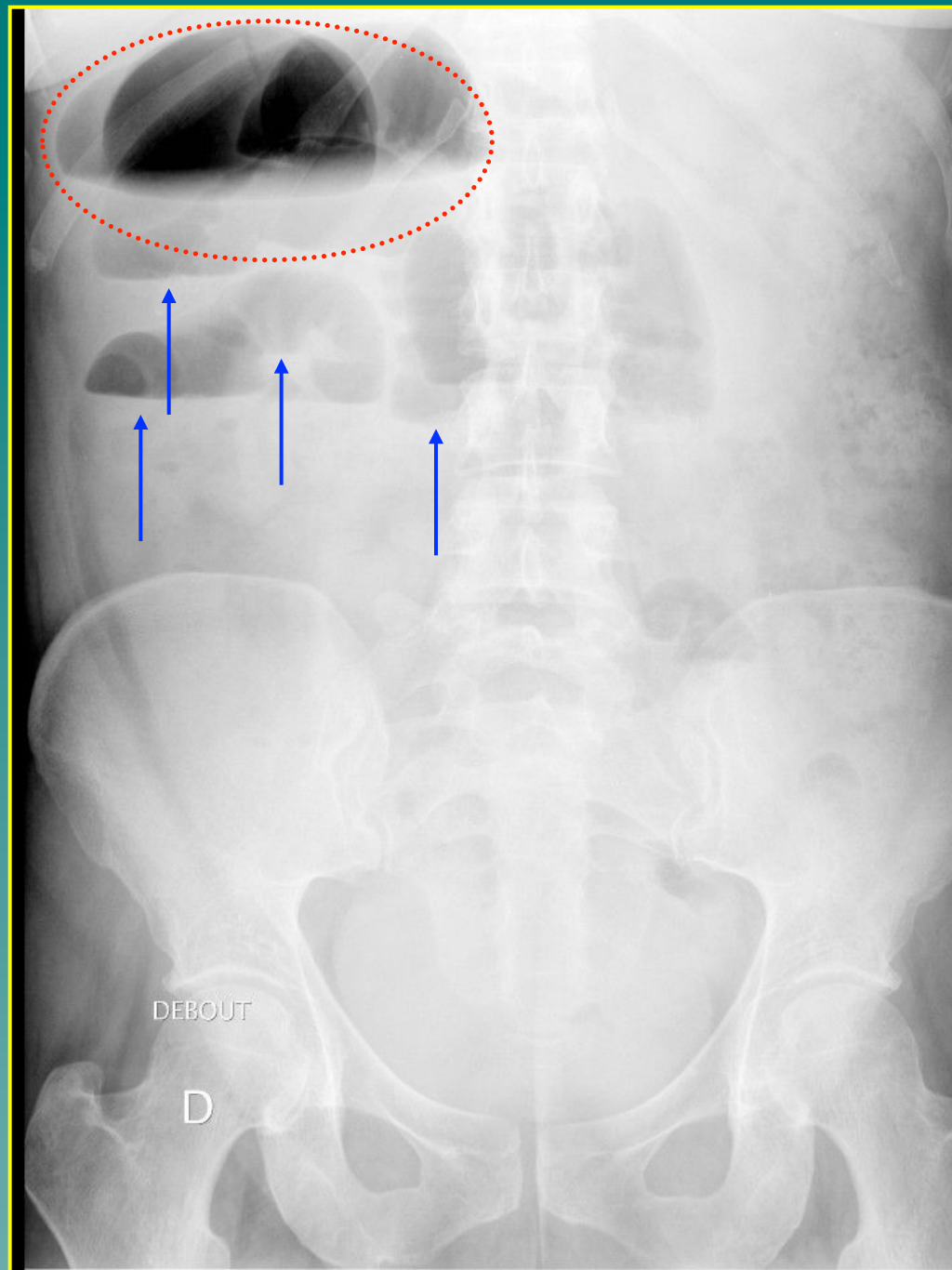

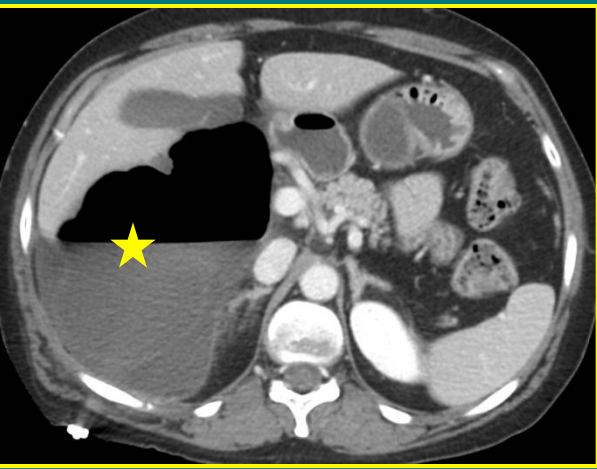

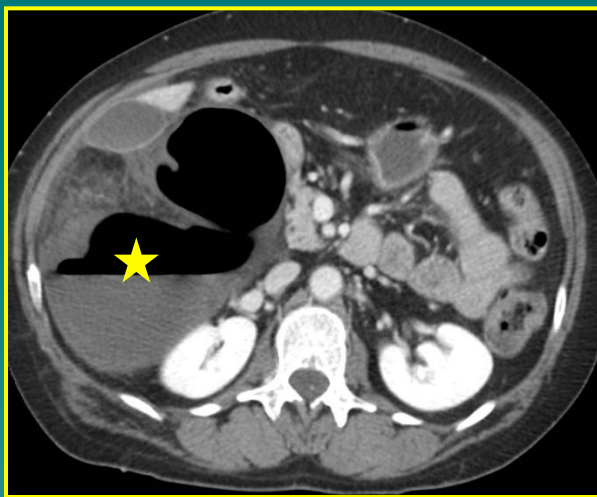

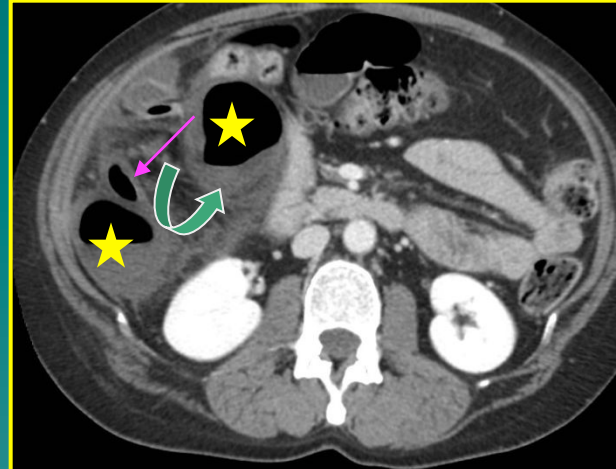

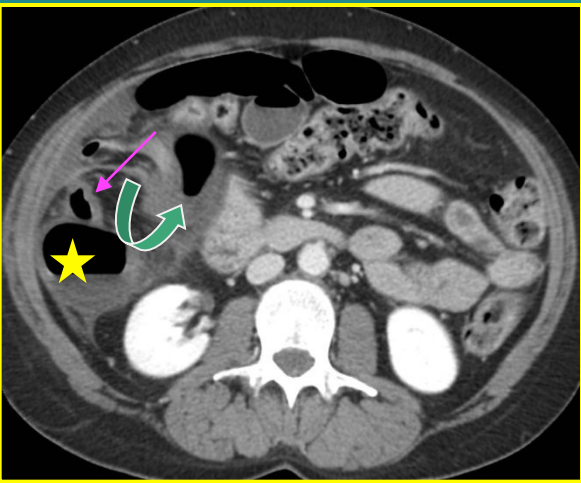

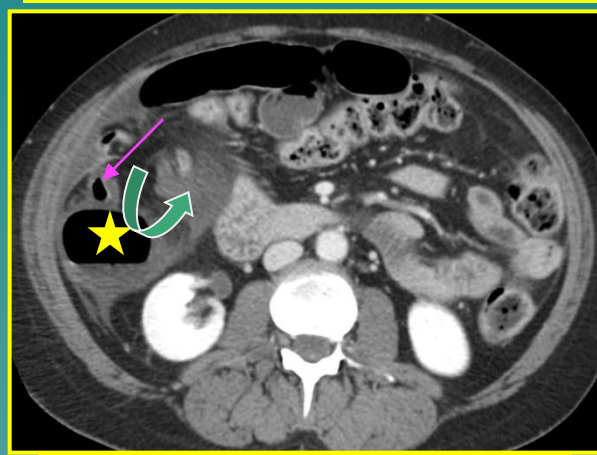

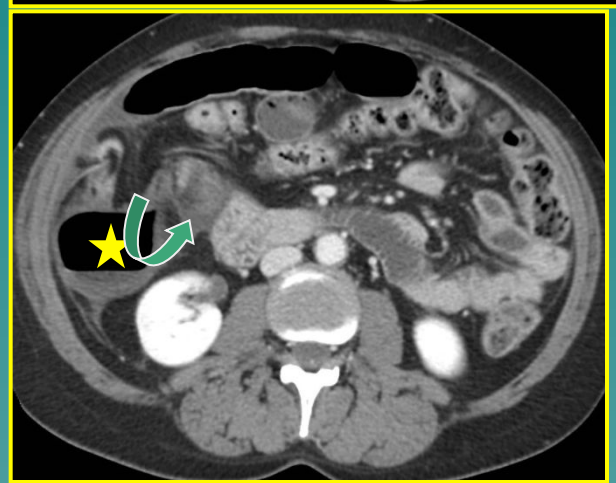

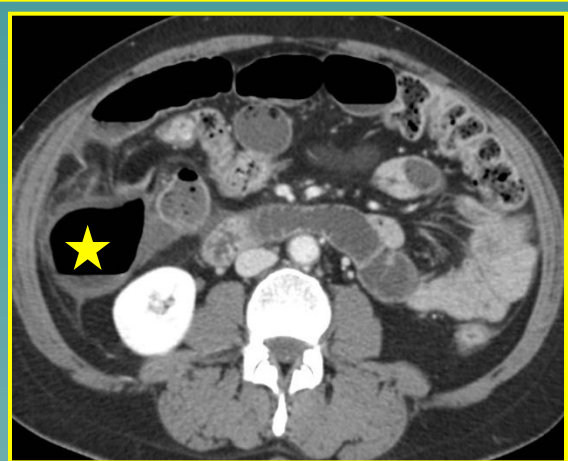

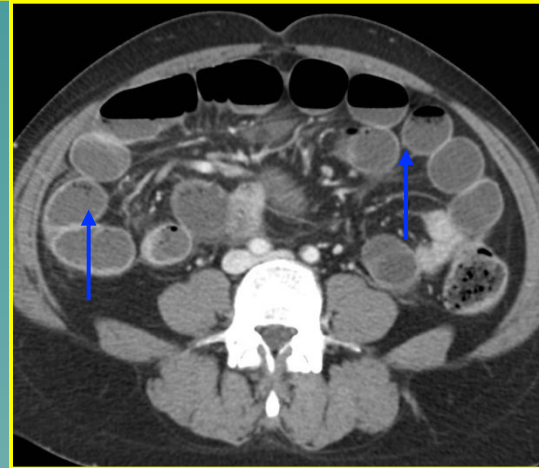

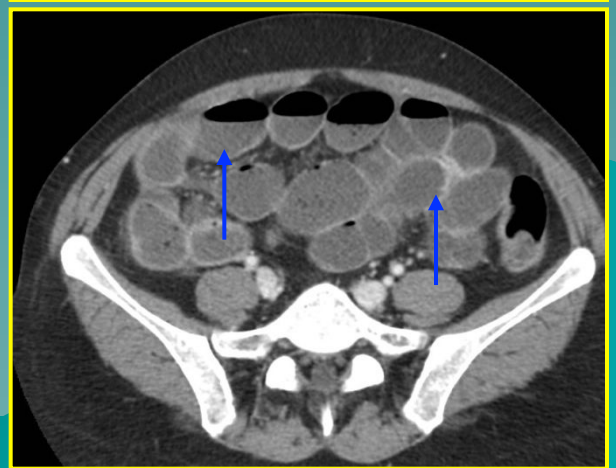

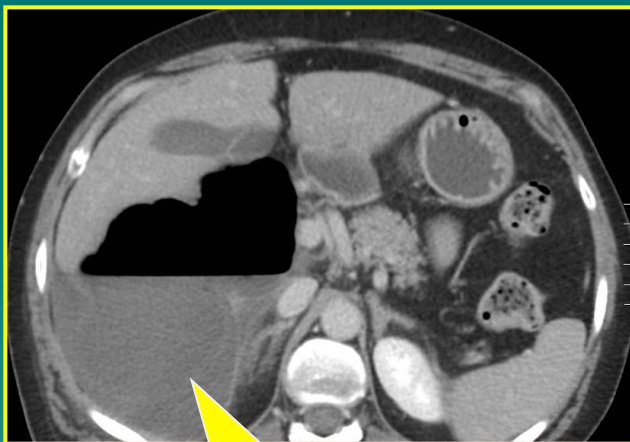

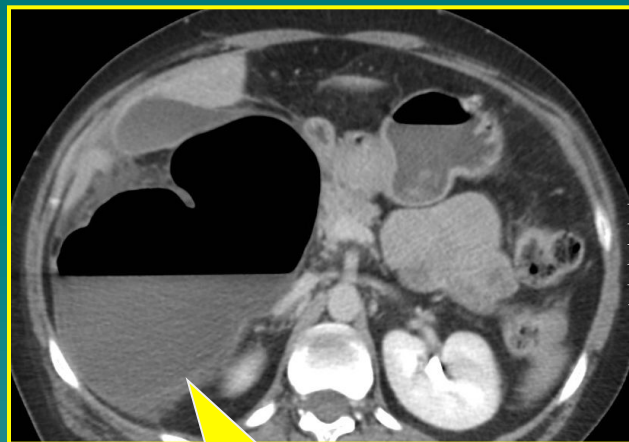

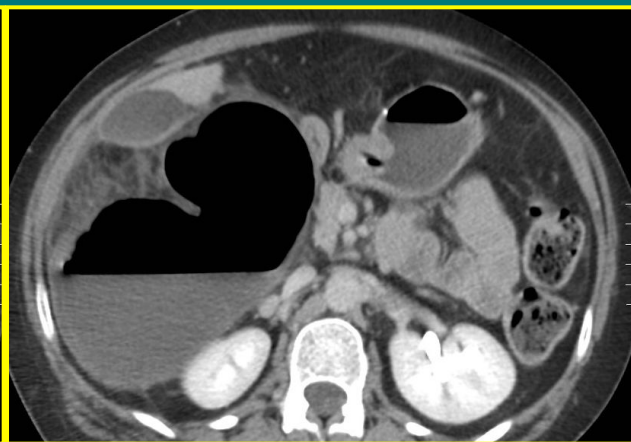

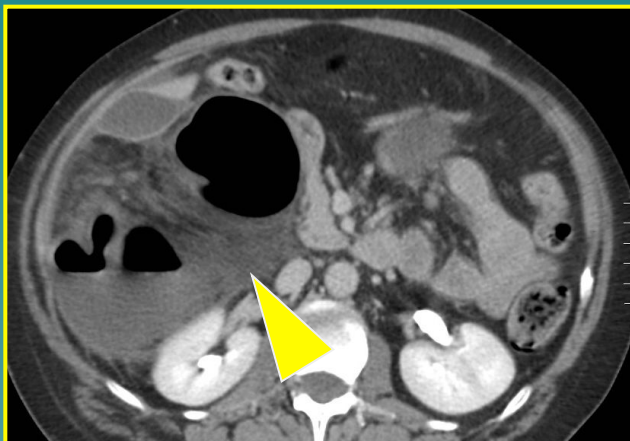

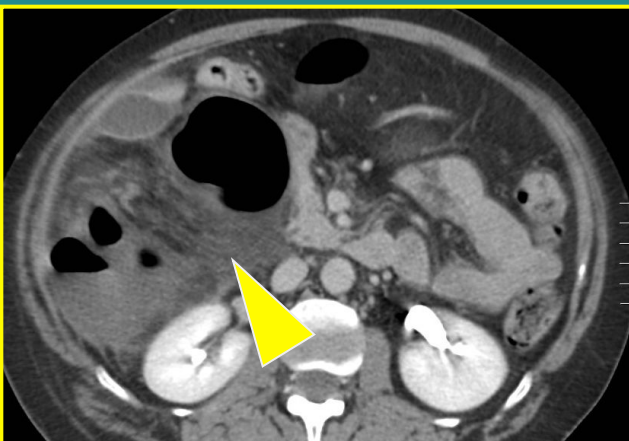

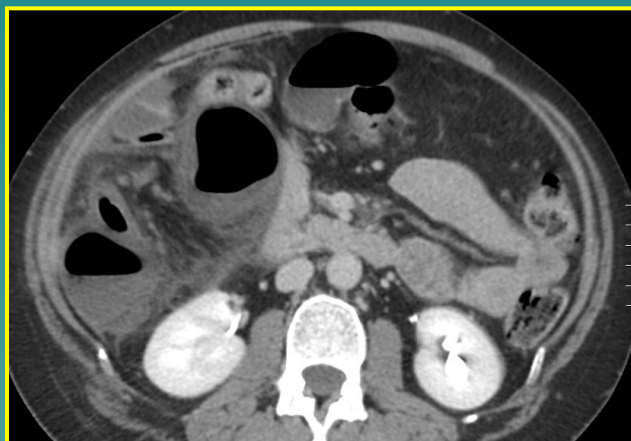

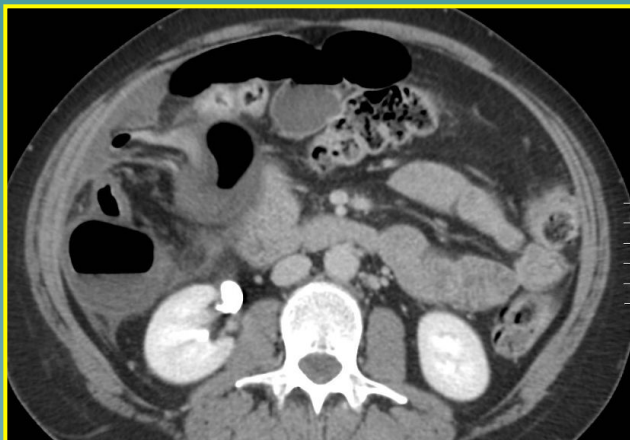

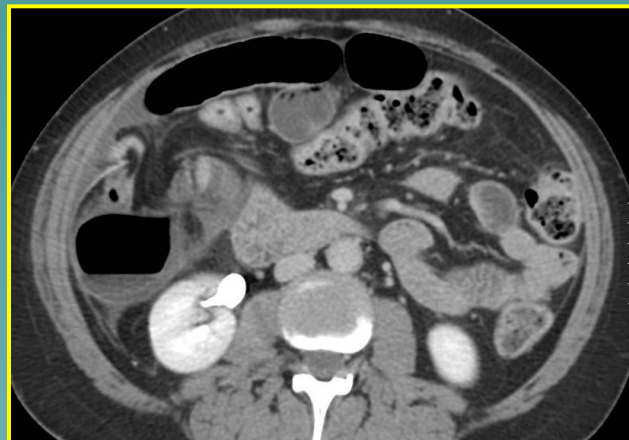

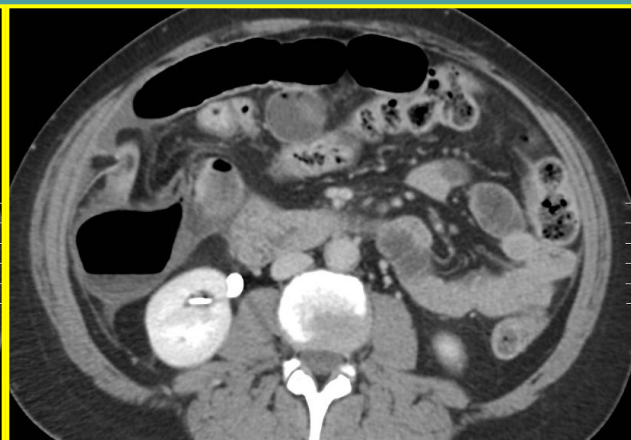

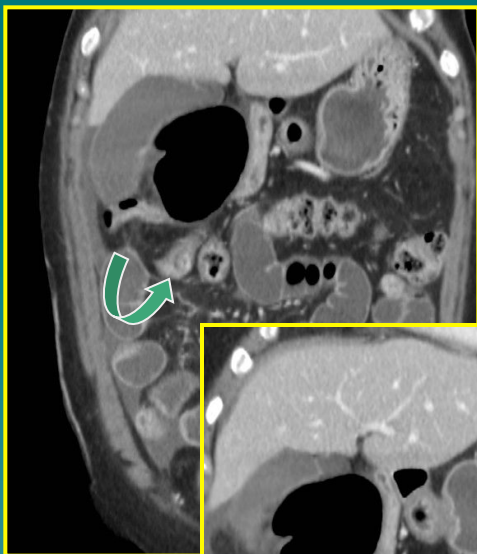

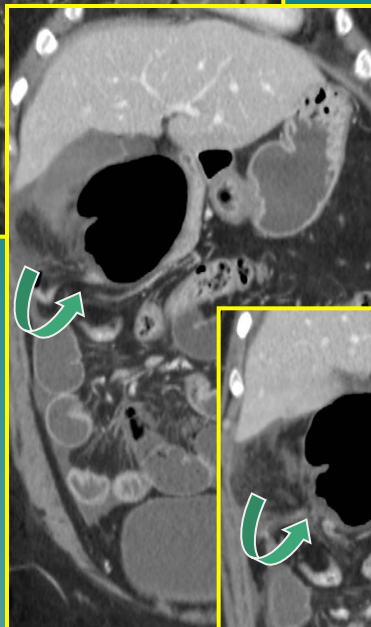

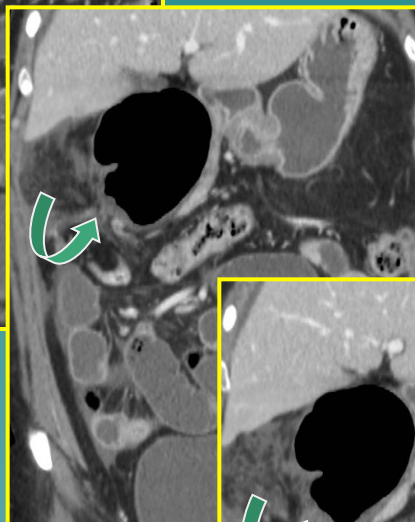

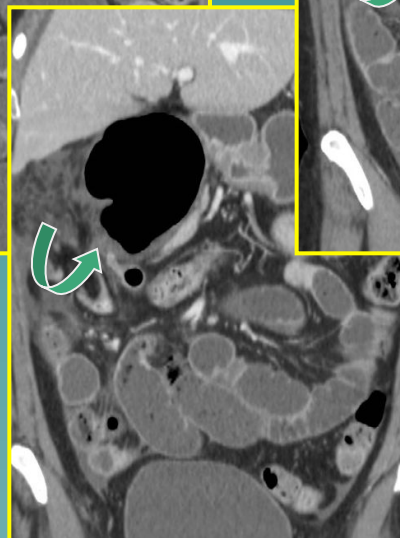

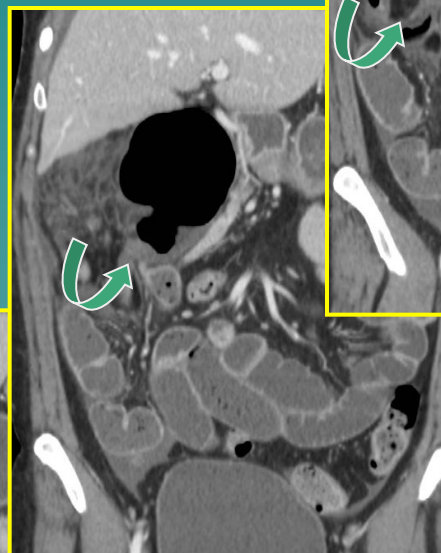

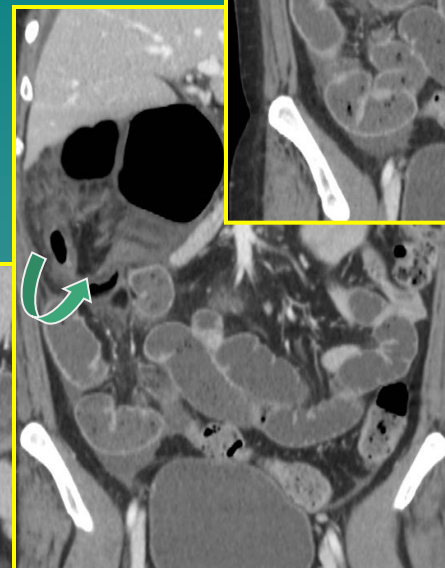

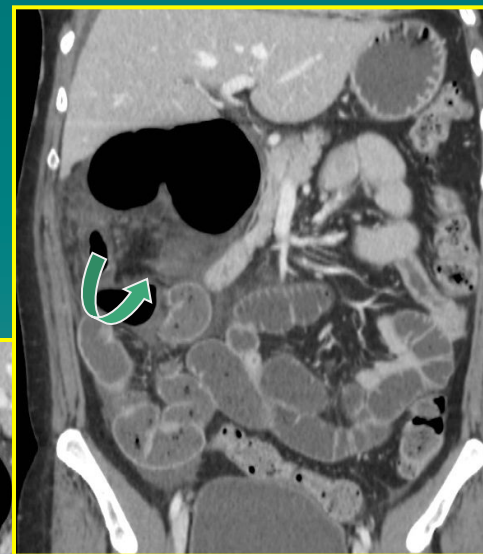

Diagnostic?

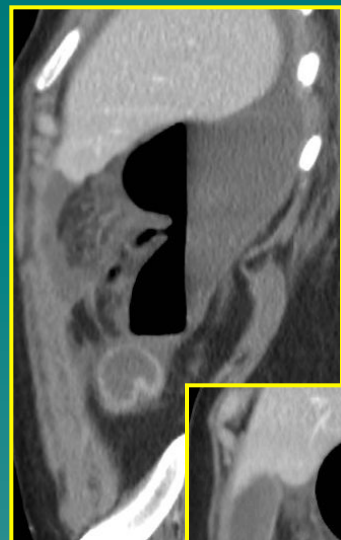

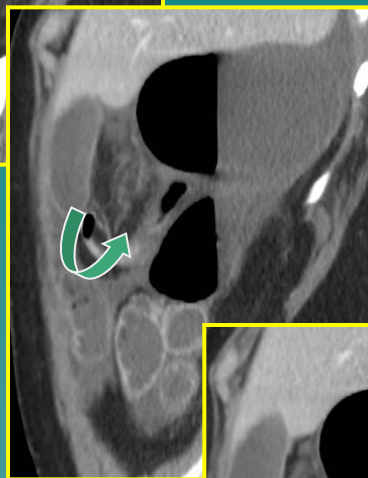

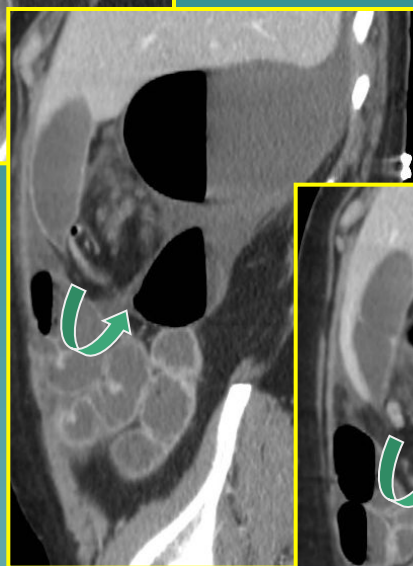

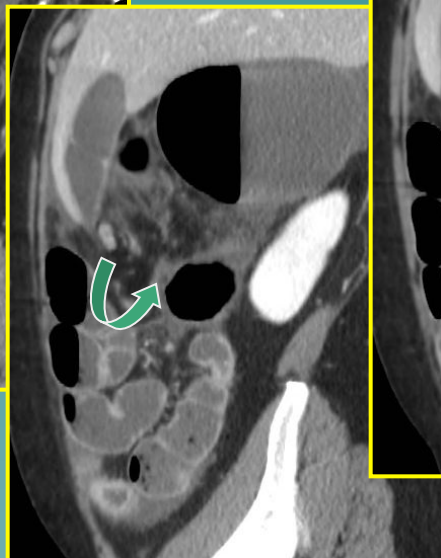

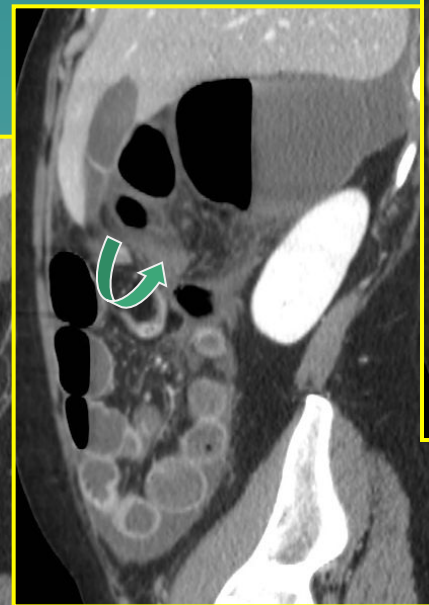

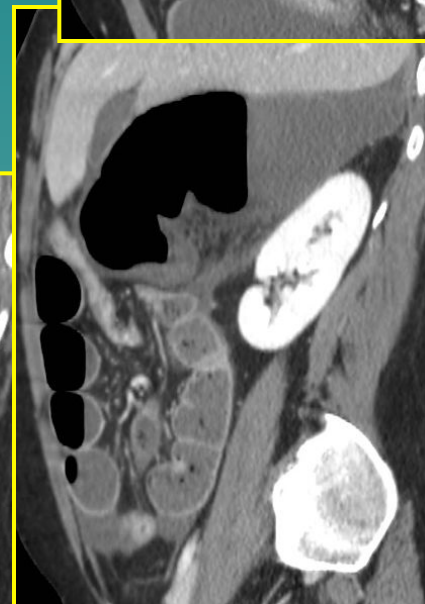

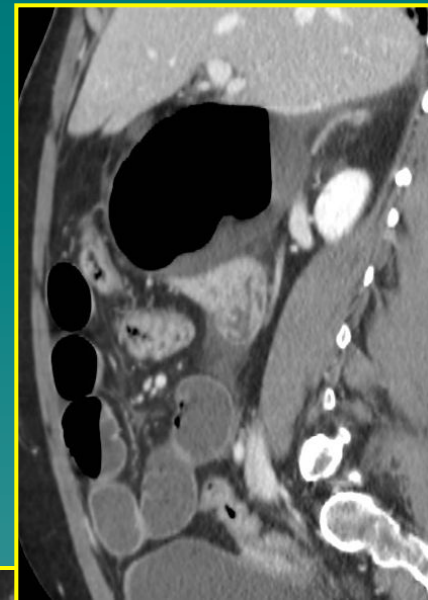

Diagnostic?

- Syndrome occlusif grèle
- volvulus du caecum
- défaut d'accolement du facia de Toldt droit
- souffrance du caecum et de la dernière anse iléale.

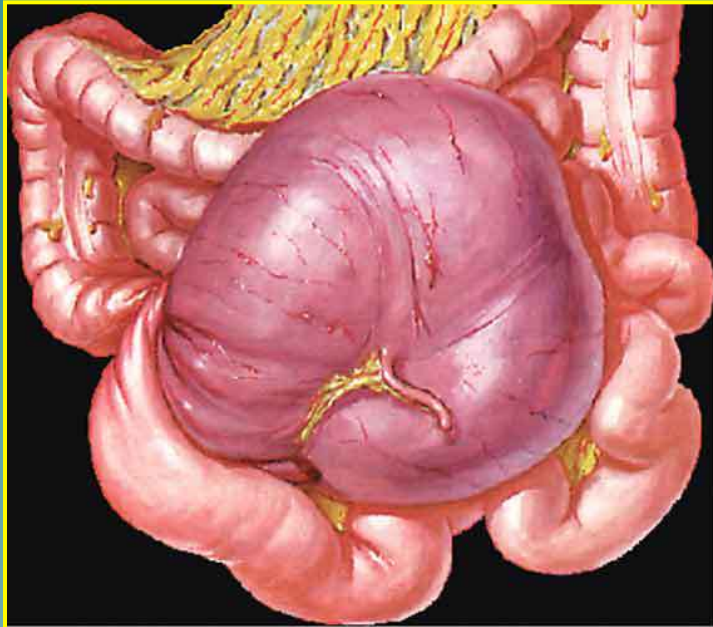

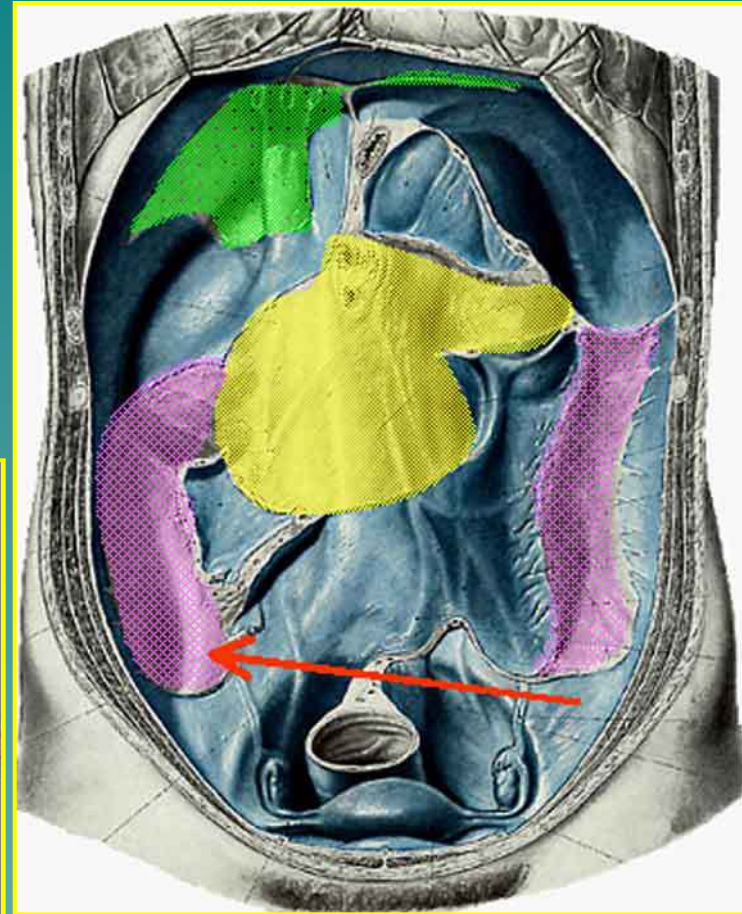

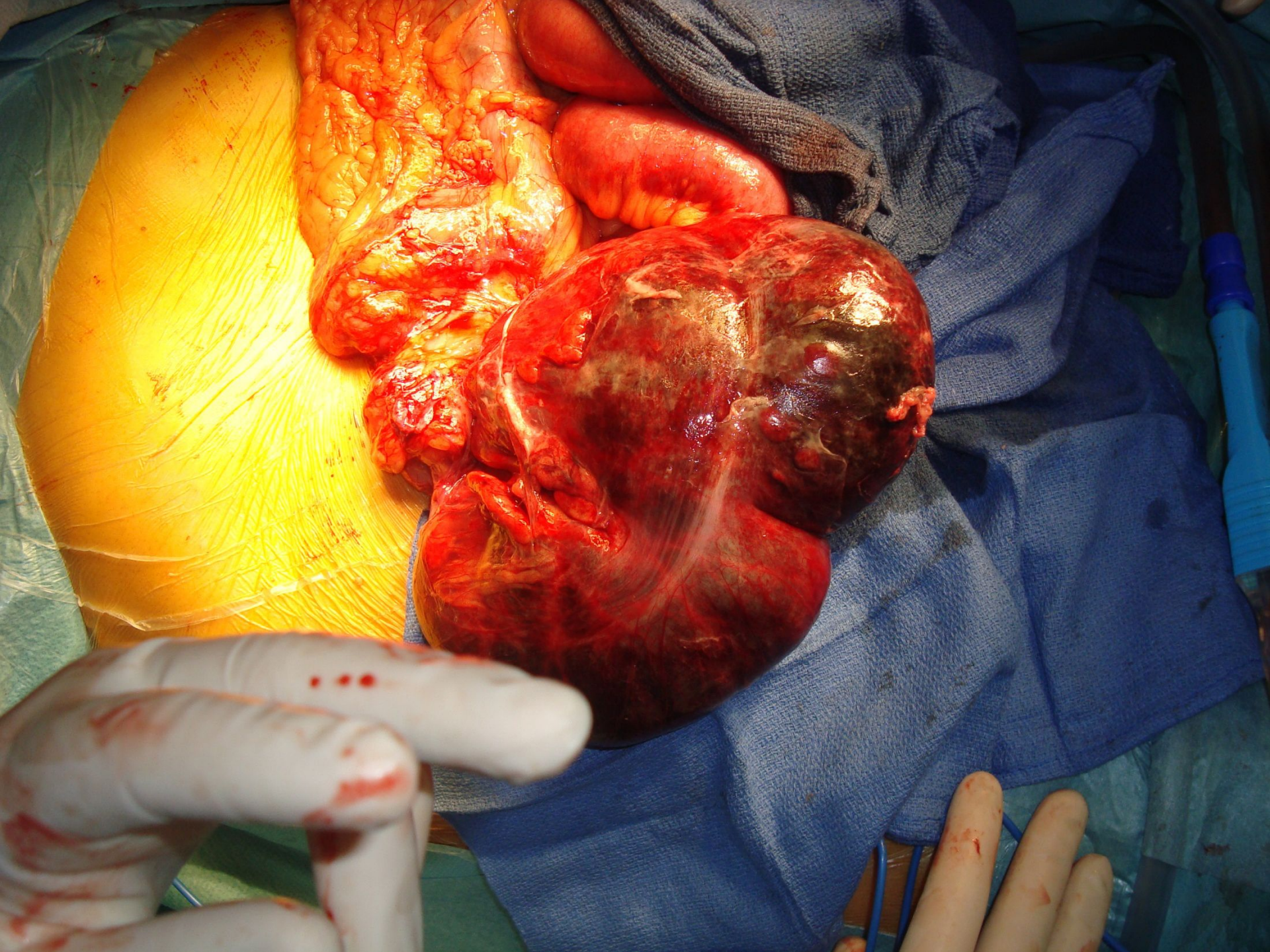

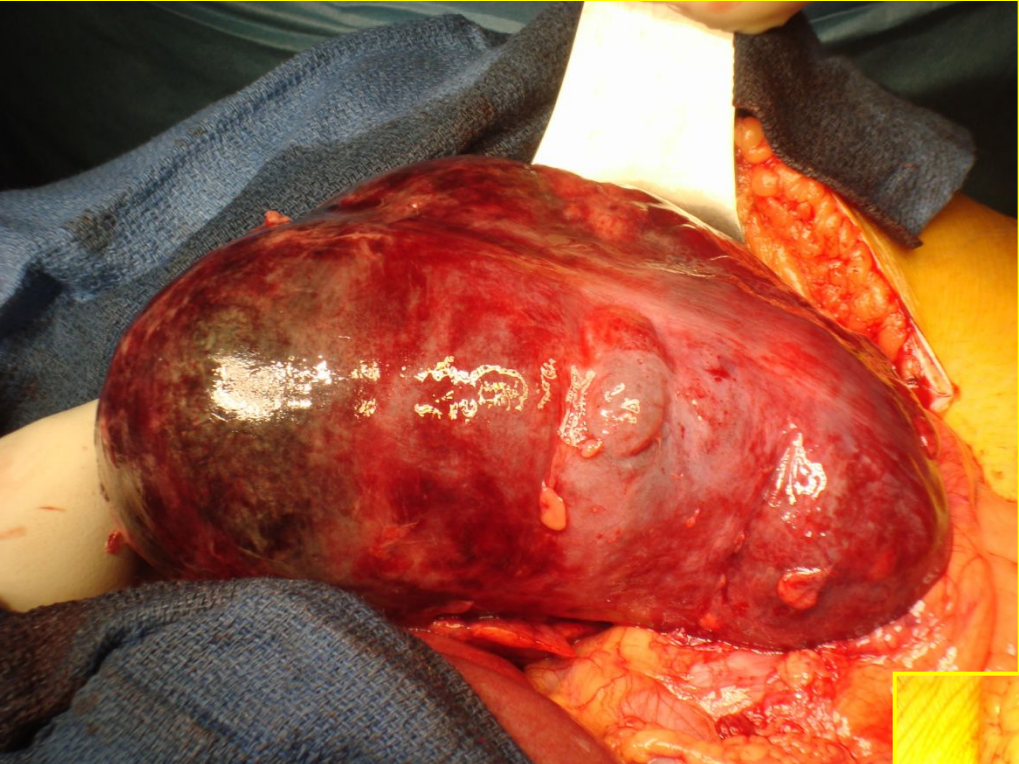

Le caecum était situé dans l’ hypochondre droit.
Ses parois ainsi que celles de celles de la dernière anse iléale étaient noires

Traitement :
Résection iléocaecale avec iléostomie et colostomie